

# **International Journal of Orofacial Biology**

## **Case Report**

# Surgical Management of Impacted Bilateral Mandibular Molars Adjacent to Inferior Alveolar Nerve to Avoid Paresthesia of Lower Lip

Dr. Sanjay Talnia<sup>1</sup>, Dr. Sandeep Singh Sihmar<sup>2</sup>, Dr. Shalini Rathi, <sup>3</sup> Dr. Apeksha Raina<sup>4</sup>

I Assistant Professor in Department of Dentistry, Adesh Medical College & Hospital, Sahabhad, Kurukshetra, Harayana, India.

2Senior Lecturer, Dept. of Oral Pathology and Microbiology, Daswani Dental College, Kota, Rajasthan, India.

3Senior Lecturer, Dept. of Oral Medicine and Radiology, Maharaja Ganga Singh Dental College, Sriganganagar, Rajasthan, India.

4Junior Resident, Department of Oral and Maxillofacial surgery, M.M.College of Dental Sciences & Research, Mullana, Ambala, Haryana, 133207.

How to cite: Sanjay Talnia et al, Surgical Management of Impacted Bilateral Mandibular Molars Adjacent to Inferior Alveolar Nerve to Avoid Paresthesia of Lower Lip: - A Case Report. Int. J Orofac Biol 2022; 6: 1:32-39. DOI: https://doi.org/10.56501/intjorofacbiol.v6i1.537

#### **Abstract**

The extraction of impacted 3<sup>rd</sup> molar is most frequently performed surgery now-a-days as it can lead to infections, cysts, tumors, neuralgiform pain, and disturbances of occlusion, masticatory dysfunctions and myoarthropathies. Damage to inferior alveolar nerve leads to impairment of sensation in the lower lip, which is most unpleasant postoperative complication. For surgical removal of impacted mandibular molars, relative position of inferior alveolar nerve with mandibular 3<sup>rd</sup> molar is of utmost importance. There are number of positions in which inferior alveolar nerve is located in relation to impacted 3<sup>rd</sup> molar which, either in a direct contact with the 3<sup>rd</sup> molar or has no contact at all. While performing surgical procedures in the vicinity of 3<sup>rd</sup> molar, Inferior Alveolar Nerve can be damaged but with high expertise and precision the operator can spare the nerve without any injury. In this case report, we discuss about the surgical management of a case with bilateral impacted 38, 47, near the Inferior alveolar nerve to avoid paraesthesis of lip.

Keywords: Paresthesia, Myoarthropathies, Mandibular, Alveolar, Neuralgiform.

## Address for Correspondence:

Dr.Sandeep Singh Sihmar, Senior Lecturer, Dept. of Oral Pathology and Microbiology, Daswani Dental College, Kota, Rajasthan, India. Email Id – sssihmar10@yahoo.in

## INTRODUCTION

The major basic cause of aberrant/impacted teeth in the adults of Western Europe, Great Britain and Ireland, U.S.A, and Canada is due to artificial feeding of babies, the habits developed during childhood, due to cross breeding, more consumption of sweet food by the children and youth which produces disproportion in the jaws and the teeth.<sup>1</sup>

The extraction of impacted 3<sup>rd</sup> molar is most frequently performed surgery now-a-days as it can lead to infections, cysts, tumors, neuralgiform pain, and disturbances of occlusion, masticatory dysfunctions and myoarthropathies. However, it is associated with various complications especially in geriatric group. The most common complications include disturbances of sensation, infection of socket, residual root tips and fracture of jaw. Damage to IAN leads to impairment of sensation in the lower lip, which is most unpleasant postoperative complication.<sup>2</sup>

For surgical removal of impacted mandibular 3<sup>rd</sup> molar, relative position of inferior alveolar nerve with mandibular 3<sup>rd</sup> molar is of utmost importance. There are number of positions in which inferior alveolar nerve is located in relation to impacted 3<sup>rd</sup> molar which include inferior, buccal, lingual and inter-radicular. The nerve is either in a direct contact with the 3<sup>rd</sup> molar or has no contact at all. While performing surgical procedures in the vicinity of 3<sup>rd</sup> molar, IAN can be damaged but with high expertise and precision the operator can spare the nerve without any injury.

#### CASE REPORT

We present a case of 23-year-old female patient, who consults with the Maxillofacial surgery department due to pain in the back side of lower jaw bilaterally since a month. Patient was otherwise healthy with no past medical or dental history. On clinical examination, patient had pericoronitis in relation to 47 which was reddish in colour and tender on palpation. No restriction in the mouth opening was noticed. The orthopantomogram was revealed horizontally impacted mandibular 2<sup>nd</sup> molar on right and 3<sup>rd</sup> molar in left side.

Figure-1: OPG Showing Bilateral Impacted Molars (34 &47)

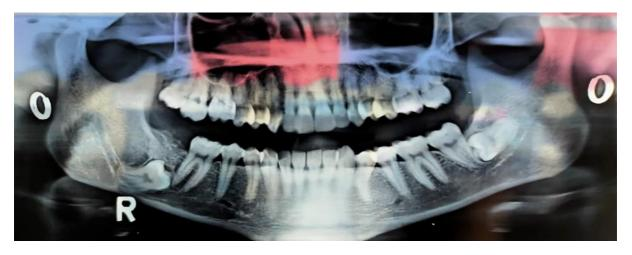

A Cone beam CT was also performed to check the relationship of impacted mandibular 2<sup>nd</sup> molar with inferior alveolar canal. CBCT showed the evidence of narrowing of the canal on right side with no gap between the inferior alveolar canal and roots of impacted 47 while on left side there was a distance of just 0.1mm between roots of 38 and inferior alveolar canal.

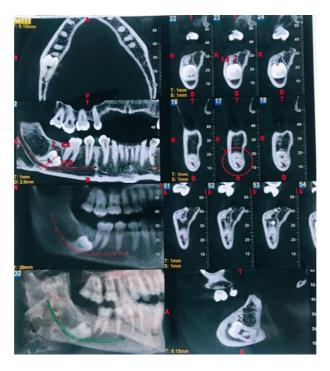

Figure-2: CBCT scan showing relation between roots of 46 with 47.



Figure 3: CBCT scan showing relation between IAN and 38,

Based on the reports of OPG and CBCT, patient was planned for surgical extraction of bilateral mandibular molars impactions. A complete Hemogram test of the patient was performed which turned out to be normal. Surgical extraction of 38 and 47 was performed by giving a Ward's one incision without injuring the inferior alveolar nerve. Closure of flaps was done using 3-0 RC silk suture. There was no sign of paresthesia on first post-operative day.

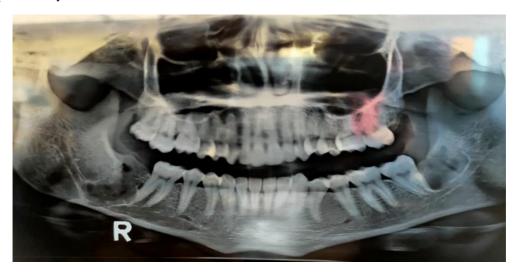

Figure 4: OPG showing post-operative healing of bone.

On 2<sup>nd</sup> and 3<sup>rd</sup> postoperative day, a mild swelling was seen on right side of the face. Patient had no complaint of pain or paresthesia. Neurosensory testing was done using both mechanoceptive method (i.e. 2-point discrimination method) and nociceptive method (i.e. pinprick method). Patient was checked for paresthesia from 1st to 7th postoperative day and after 1 month, 3 months and 6 months interval.

## DISCUSSION

Impacted tooth is a tooth which is completely or partially unerupted and is positioned against another tooth, bone or soft tissue so that its further eruption is unlikely, described according to its anatomic position.<sup>3</sup> Most of the researchers suggest that the females have a higher incidence of, mandibular third molar impaction when compared to males.<sup>4</sup>

Both clinical and radiographic evaluation is necessary for assessment of impacted tooth. For image accuracy, CBCT machines provide isotropic voxels i.e. equal in all three proportions as compared to anisotropic voxels found in conventional CT. Although CT voxel surfaces can be as small as 0.625 mm square, their depth is usually in the order of 1–2 mm where as CBCT produces sub-millimeter resolution ranging from 0.4 mm to as low as 0.09 mm. This sub-millimeter resolution of CBCT is precise enough for measurements in oral & maxillofacial applications fulfilling the need of exactness required for implant site assessment and orthodontic analysis.<sup>5</sup>

### The clinical physical evaluation includes:-

- Movement of mandible
- Inspection and Palpation of TMJ
- Appearance of soft tissue overlying the impacted teeth

- Determination of mobility characteristics of cheeks and lips
- Size and contour of tongue

## Radiographic evaluation includes:-

- Inferior alveolar nerve and vessels.
- Contact with second molar.
- Assessment of root morphology.
- Density of surrounding bone.
- Size of follicular sac.
- Nature of overlying tissues.
- Relationship with adjacent teeth.
- Relationship to body and ramus of mandible.6

Gradual evolutionary reduction in the size of the human mandible/maxilla has resulted in smaller arches that may accommodate the corresponding molars,7 since mandibular 3<sup>rd</sup> molars are last to erupt hence there are relatively higher chances of them to become impacted.<sup>6</sup>

Surgical extraction of impacted 3rd molars are also associated with some rare complications include severe trismus, oro-antral fistula, iatrogenic damage to adjacent tooth, buccal fat herniations, iatrogenis fracture of mandible.<sup>6</sup>

Assessment of position and relationship of 3<sup>rd</sup> molar with IAN should be done preoperatively to minimise the risk of nerve injury. Now-a-days various radiographic markers are used by the clinicians to indicate a relationship between inferior alveolar canal and mandibular 3<sup>rd</sup> molars. With the introduction of Cone beam CT there is a reduced radiation exposure to the patient as compared to conventional CT and it also gives a precise bucco-lingual position of 3<sup>rd</sup> molar in relation to inferior alveolar canal.

	Lingual	Interradicular	Buccal	Inferior
Contact: NO bone tissue between mandibular canal and third molar	300000000	000 000 000	100 A 500	2000
No Contact: bone tissue between mandibular canal and third molar	See of the	OCH CPS	To a train	100 0 0 0 0 0 0 0 0 0 0 0 0 0 0 0 0 0 0

1. Classification of the position and relationship of the third molar root to the mandibular canal, as seen on CBCT images.

The panoramic radiograph is the standard diagnostic tool in the preoperative assessment of mandibular third molars and their relationship with the mandibular canal. In cases having close relationship between the mandibular canal and the third molar, CBCT has a relatively low accuracy in predicting IAN exposure. However, CBCT is highly reliable in determining the bucco-lingual position of the inferior alveolar canal w.r.t third molar. In cases where IAN is placed lingually to the third molar root, patients develop a higher risk of IAN injury.<sup>7</sup>

Lower lip numbness is a common symptom that occurs due to damage, injury, or irritation of the inferior alveolar nerve or its mental branch. It is usually described by a patient as a unilateral loss of sensitivity of the lower lip and gums, numbness, a tingling sensation, and dryness of the affected mucosa. It is often preceded by intense pain and burning sensation in the affected area. Furthermore, most of reported cases were from lower molars or premolars. The implant endodontic causes extrusion of the materials used in treatment, irrigation liquids, over instrumentation, elevated temperatures proximal to the inferior alveolar nerve. Moreover, orthogenetic surgery, localized and metastatic neoplasms, malignant blood diseases, metastatic tumors in the mandible, and certain systemic disorders represent other reasons. In addition, acute or chronic periodontal infection can cause irritation or damage to the inferior alveolar nerve or its mental branch resulting in paresthesia or anesthesia of the lower lip. This can be occur even before or after endodontic therapy.<sup>8</sup>

Table 1 - Surgical Imaging protocols for CBCT examination 9

Resolution	Voxel size mm <sup>3</sup>	Field of View(α,h,cm)	Examination
	0.00.0.125	G 11 437.4	Endodontic, localised periodontal
Fine	0.08-0.125	Small.eg 4X4	problems, short span implant related applications, complex extractions.
			Multiple implants or impactions
	0.125-0.25	Medium, eg 8X5	associated with vital anatomical structures
			generalised periodontal problems.
			3-D modelling, single or dual full arch
	>0.3	Medium eg 10X5-10X10	implant assessment/bilateral TMJ
General			assessment.
			3-D modelling, cephalometric & metric &
	>0.3	Large, eg>10X10cm	craniofacial applications, bilateral TMJ
			assessment.

Table 2 - The nerve injury or damage usually occurs in three forms  $^{10}$ 

Neuropraxia	Compression of the nerve with no structural damage.
Axonotmesis	Rupture of axons within an intact nerve sheath.
Neurotmesis	Complete severance of a peripheral nerve.

Table 3 - Sensory nerve disturbances 10

Anaesthesia	Absence of all sensory modalities.	
Paraesthesia	An abnormal sensation (tingling), whether spontaneous or evoked.	
Dysaesthesia	An unpleasant abnormal sensation, whether spontaneous or evoked.	
Hyperaesthesia	Increased sensitivity to stimulation, excluding special senses.	
Hypoaesthesia	Diminished sensitivity to stimulation, excluding special senses.	

#### CONCLUSION

In this case report, we discussed the surgical management of a case with bilateral impacted mandibular molars in vicinity of inferior alveolar nerve and avoided paraesthesis of lip.

## Financial support and sponsorship

Nil

#### **Conflicts of interest**

There are no conflicts of interest

#### REFERENCES

- 1.Santosh P: Impacted Mandibular Third molar: Review of Literature and a proposal of a Combined Clinical and Radiological Classification. Annals of Medical and Health sciences Reserach, Jul-Aug 2015, Vol -5, Issue-4, page-229-234.
- 2.Steed MB. The indications for third molar extractions. J Am Dent Assoc 2014;145:570 3.
- 3. Janakiraman EN, Alexander M, Sanjay P. Prospective analysis of frequency and contributing factors of nerve injuries following third-molar surgery. Journal of Craniofacial Surgery. 2010 May 1;21(3):784-6.
- 4.Kruger E, Thomson WM, Konthasinghe P. Third molar outcomes from age 18 to 26: findings from a population-based New Zealand longitudinal study. Oral Surgery, Oral Medicine, Oral Pathology, Oral Radiology, and Endodontology. 2001 Aug 1;92(2):150-5.
- 5. Venkatesh E, Venkatesh S: Cone Beam Computed Tomography: Basic and Applications in Dentistry, J Istanbul Univ Fac Dent 2017;51(3 Suppl 1): S102-S121.
- 6. Vasir NS, Robinson RJ. The mandibular third molar and late crowding of the mandibular incisors a review. Br J Orthod 1991;18:59 66.
- 7.Grover PS, Lorton L. The incidence of unerupted permanent teeth and related clinical cases. Oral Surgery, Oral Medicine, Oral Pathology. 1985 Apr 1;59(4):420-5.
- 8.Riyahi A.M, Abdelhamied Y et al: Lower lip paresthesia as a sequel of mental nerve irritation secondary to periradicular periodontitis. 2018 Saudi Endodontics Journal, page-55-57.
- 9.Dawood A, Patel S, Brown J: Cone beam CT in dental practice, British Dental Journal, Vol-207, No.1, Jul 11 2009. Page-23-28.

10.Jerjes W, Swinson B et al: Paraesthesia of the lip and chin area resolved by endodontics treatment: A case report and review of the literature. British dental journal ,Vol 198 No.12, June 25;2005.





Published by MM Publishers https://www.mmpubl.com/ijofbio

This is an open access journal, and articles are distributed under the terms of the Creative Commons Attribution-NonCommercial 4.0 International License, which allows others to remix, tweak, and build upon the work non-commercially, as long as appropriate credit is given and the new creations are licensed under the identical terms.

To view a copy of this license, visit http://creativecommons.org/licenses/by-nc/4.0/ or send a letter to Creative Commons, PO Box 1866, Mountain View, CA 94042, USA.

Copyright ©2022 Dr.Sanjay Talnia, Dr.Sandeep Singh Sihmar, Dr.Shalini , Dr.Apeksha Raina