Original Article

A Comparative Evaluation of Formocresol and Sodium Hypochlorite as Agents for Pulpotomy in Primary Molars: A Pilot Study

K. Srikanth Reddy, N. Venugopal Reddy, V. Daneswari, M. Ajay Reddy, K. Harivinder Reddy, B. Rangarao Department of Pedodontics and Preventive Dentistry, Mamata Dental College, Khammam, Telangana, India

Abstract

Aim: This *in vivo* study was carried out to assess the clinical and radiographic evaluation of pulpotomy in primary molars, following the use of formocresol (FC) versus sodium hypochlorite (NaOCl) 5%. **Materials and Methods:** In the present study, pulpotomies were conducted on sixty primary molars of 5–8-year-old children who referred to the Department of Pediatric Dentistry. The selected teeth were equally distributed and randomly assigned into two groups of FC and NaOCl 5%. After taking the initial radiographs, standard pulpotomy was carried out using FC and NaOCl 5%; pulp chamber was filled with intermediate restorative material and restored with stainless steel crown cemented with glass ionomer cement. **Results:** The control (FC) and experimental (NaOCl 5%) groups demonstrated 96.3% clinical success at 3 and 6 months. The NaOCl group had 88.9% radiographic success at 3 months and 88.4% at 6 months. The FC group had 76.9% and 72% radiographic success at 3 and 6 months, respectively. No significant differences were found in clinical and radiological outcomes between two groups at 3 and 6 months (Pearson's test, Fishers exact test; P = 0.02 and P = 0.05, respectively). **Conclusion:** Based on the results of this study, NaOCl demonstrated clinical and radiological success comparable to FC.

Keywords: Formocresol, primary molars, pulpotomy, sodium hypochlorite

INTRODUCTION

Pulpotomies in the primary teeth continues to be one of the most common treatments in pediatric dentistry. The main objective of the pulpotomy is to maintain radicular pulp asymptomatic without adverse clinical signs or symptoms, such as sensitivity, pain, or swelling.^[1] Only in this way could early root resorption be preserved and teeth enter into exfoliative process at the appropriate time.^[2] Hence, the ideal requisites of any pulpotomy material should be bactericidal, harmless to pulp and surrounding structures, should promote healing of remaining radicular pulp without interfering with the physiologic root resorption, and should not possess any toxicity.^[3]

Formocresol (FC) [Figure 1], a devitalizing agent, has been a popular pulpotomy medicament for many years.^[4] Despite its high success rate over the past years, FC's use as a pulpotomy agent has been challenged due to pulpal inflammatory response,^[5] systemic disturbances,^[6] cytotoxicity,^[7] immunologic responses,^[8] and mutagenic and carcinogenic potential.^[9]

| Access this article online | | | |
|----------------------------|---------------------------------------|--|--|
| Quick Response Code: | Website: www.ijpedor.org | | |
| | DOI: 10.4103/ijpr.ijpr_9_17 | | |

These findings have led researchers to look for an alternative to FC. Accordingly, various pulpotomy medicaments such as glutaraldehyde, calcium hydroxide, adhesive liners, ferric sulfate, enamel matrix derivative, mineral trioxide aggregate, bioactive glass, bone morphogenic protein, pulpotec, collagen, and other techniques such as electrosurgery and lasers have been tried out with variable clinical and radiological success in both primary and permanent dentition.^[10]

Sodium hypochlorite (NaOCl) [Figure 2] seems to be a suitable alternative for FC. Used for over four decades^[11] as the most popular endodontic irrigant available, it has been shown to be a very good antimicrobial^[12] and hemostatic agent,^[13] two important factors in primary teeth pulpotomy.

Address for correspondence: Dr. K. Srikanth Reddy, Department of Pedodontics and Preventive Dentistry, Mamata Dental College, Khammam, Telangana, India. E-mail: kolasrikanthreddy@gmail.com

This is an open access article distributed under the terms of the Creative Commons Attribution-NonCommercial-ShareAlike 3.0 License, which allows others to remix, tweak, and build upon the work non-commercially, as long as the author is credited and the new creations are licensed under the identical terms.

For reprints contact: reprints@medknow.com

How to cite this article: Reddy KS, Reddy NV, Daneswari V, Reddy MA, Reddy KH, Rangarao B. A comparative evaluation of formocresol and sodium hypochlorite as agents for pulpotomy in primary molars: A pilot study. Int J Pedod Rehabil 2017;2:60-5.

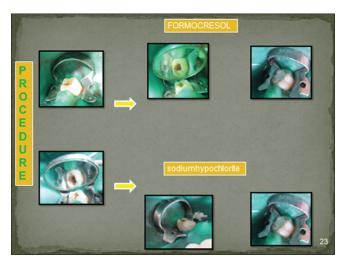

Figure 1: Pulpotomy procedure.

Consequently, the aim of this study has been undertaken to evaluate and compare 5% NaOCl and FC as pulpotomy medicaments in the deciduous teeth by clinical and radiographic methods.

MATERIALS AND METHODS

A randomized clinical trial was reviewed and approved by the Institutional Human Ethical Committee in accordance with the Declaration of Helsinki. The procedure and the possible discomforts or risks versus benefits were explained to the subjects and their parents/guardians, and informed consent was obtained before the initiation of the CONSORT 2010 Statement: Updated guidelines for reporting parallel group randomized trials.^[14]

Participants

Experimental participants selected for this study were cooperative, healthy children aged between 5–8 years who were being treated in the Department of Pedodontics and Preventive dentistry, Mamata Dental College and Hospital, Khammam. The selection criteria for the patients and teeth are as follows.

Patient selection criteria^[15,16]

- 1. Absence of systemic disease such as bacterial endocarditis, kidney disease, leukemia, diabetes, neutropenia, and bleeding problems
- 2. Absence of any type of medical treatment or continues use of any medication
- 3. Absence of drug allergies, anesthetics, and environmental allergies
- 4. Patients' compliance with the treatment.^[15,16]

Teeth selection criterion^[17]

Teeth with no clinical or radiographic pulpal degeneration.^[17]

Clinical selection criteria

- 1. Teeth with deep decay lesions and no symptoms
- 2. Teeth with vital pulp exposed by decay; no spontaneous pain; and absence of edema, pain, and fistula

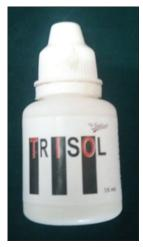

Figure 2: FMC (Kayvee Aero Pharmaceutics) to (Sultan Health care; Inc, Newyork, USA).

- 3. Absence of sensitivity on percussion
- 4. Teeth with manageable pulpal hemorrhage.

Radiographic selection criteria

- 1. Teeth with code 3 decay (radiographic spread to one-third of the dentine) and code 4 decay (radiolucency spread to one-third of the pulp) according to the codes for decay lesion grade and severity used by Ekstrand *et al.*^[18]
- 2. Teeth with no pathological root resorption
- 3. Teeth with no periradicular or furcal radiolucency
- 4. Teeth with no periradicular or furcal radiolucency
- 5. Teeth with less than one-third physiological root resorption (no resorption or one-fourth resorption of the root).^[19]

All radiographs were taken with size 0 ultraspeed dental film (Eastman Kodac Co. Rochester, NY, USA) using a Planmeca prostyle intra-X-ray unit (Helsinki, Finland) set at 70 kV, 8 mA with an exposure time of 0.32 s; patients were fitted with a lead apron and thyroid collar before radiation exposure. The dental film was positioned intraorally with a Rinn Snap-A-Ray (Dentsply Rinn, Elgin, IL, USA).

The primary molar teeth were divided into FC and NaOCl 5% according to the random number table. The caries were removed by a high-speed diamond hand-piece (NSK-Japan). After removing the pulp chamber roof, the coronal pulp tissue was removed by a round carbide bur size 0.25 and a low-speed hand-piece (NSK-Japan).

The initial hemostasis of coronal pulp occurred using a cotton saturated with normal saline (NaOCl 5%) for 1 min to ensure the healthiness of the pulp [Figure 3].

In the first group FC [Figure 4] – saturated cotton (Sultan Health Care, Inc, India) 1.5% was diluted, and in the second group [Figure 5], the cotton moistened with NaOCl 5% (Vishal company, India) was put in the pulp chamber for 1 min to perform fixation in both groups, and if bleeding was continued, the tooth would be excluded from the study. Having ensured the pulp tissue fixation. Two millimeters zonalin was placed on

the pulp chamber floor. After 1 week, the tooth was prepared for stainless steel crown (SSC) (Poly-F plus Germany).

The clinical and radiographic evaluation was performed at 3 and 6 months follow-up. The clinical success was examined in the absence of spontaneous pain, mobility, swelling, fistula,



Figure 3: Sodium hypochlorite 5% (Vishal dental care pvt, Gujarat, India).

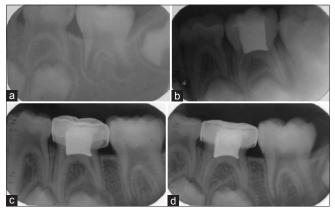

Figure 4: Formolcresol group: (a) Preoperative photograph, (b) postoperative photograph, (c) 3 months follow-up, (d) 6 months follow-up.

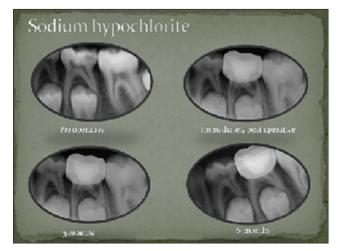

Figure 5: Sodium hypochlorite group.

gum inflammation (pain, redness, and bleeding around the teeth or SSC) and in the case of healthy SSC. Furthermore, the radiographic success was evaluated by a blind radiologist in case there were no internal or external resorption and inter-root bone damage, respectively (It should be noted that the radiographies were performed as the same condition as the initial radiography).

Statistical analysis

Data evaluation was performed using the SPSS 15.0 (IBM Corporation USA) program. Number and percentage values were used for data identification, and comparisons among groups were performed with Pearson's Chi-square test and Fisher's exact test. Values of P < 0.005 were considered statistically significant.

RESULTS

Demographic characteristics

Sixty primary molar teeth in 55 children were randomly allocated into two treatment groups.

Table 1 represents samples available for follow-up giving a total sum of 25 (FC group) and 26 (NaOCl group) subjects at 6-month interval.

The percentage of sample loss was 16.6% for FC group and 13.3% in NaOCl group at the end of 6-month interval as shown in Table 2.

Clinical findings

Clinical evaluation of all two groups at 3 and 6 months interval is represented in Table 3. The inference obtained was that in FC group, none of the cases reported with pain, draining sinus, swelling, and premature exfoliation, except for two cases where mobility was observed at the end of 3 months. At the end of 6 months, one case reported with draining sinus, two cases showed presence of swelling, mobility was in one case, and two cases showed premature exfoliation resulting in failure.

NaOCl group showed no signs of clinical pathology, except in one case each showing formation of buccal abscess at the end of 3 and 6 months interval. Thus, the clinical success rates (%) obtained in subjects reviewed after 3 and 6 months have been represented in Table 4.

| Table 1: Sample available for follow-up | | | | |
|---|--------------|-----------|--------------|-----------|
| Medicaments | 3 months | | 6 months | |
| | Total number | Follow-up | Total number | Follow-up |
| Formocresol | 30 | 26 | 30 | 25 |
| Sodium hypochlorite | 30 | 27 | 30 | 26 |

| Table 2: Percentage of sample loss | | | | |
|------------------------------------|--------------|--------------|--|--|
| Medicaments | 3 months (%) | 6 months (%) | | |
| Formocresol | 4 (13) | 5 (17) | | |
| Sodium hypochlorite | 3 (10) | 4 (13) | | |

| Clinical | Formocresol | | Sodium hypochlorite | |
|-----------------------|-------------|----------|---------------------|----------|
| parameters | 3 months | 6 months | 3 months | 6 months |
| Pain | | | | |
| Present | 0 | 0 | 0 | 0 |
| Absent | 26 | 25 | 27 | 26 |
| Draining sinus | | | | |
| Present | 0 | 1 | 0 | 0 |
| Absent | 26 | 25 | 27 | 26 |
| Abscess/swelling | | | | |
| Present | 0 | 2 | 1 | 1 |
| Absent | 26 | 23 | 26 | 25 |
| Mobility | | | | |
| Present | 2 | 1 | 0 | 0 |
| Absent | 24 | 24 | 27 | 26 |
| Premature exfoliation | | | | |
| Present | 0 | 2 | 0 | 0 |
| Absent | 26 | 33 | 26 | 27 |

Table 3: Evaluation of clinical parameter between

Table 4: Clinical success rates of two groups at 3 and 6 months

| Clinical success | Formocresol (%) | Sodium hypochlorite (%) | Р |
|--------------------------|-----------------|----------------------------|-------|
| Success rate at 3 months | 92.3 | 96.3 | 0.72 |
| Success rate at 6 months | 86 | 96.3 | 0.021 |

Pearson's Chi-square test; P>0.005 statistically not significant

Radiographic findings

In Table 5, the radiographic evaluation of all groups have been represented which demonstrates signs of pathology in four cases of FC group, wherein two cases showed interradicular radiolucency, one case had periodontal ligament (PDL) widening, and one case reported with periapical radiolucency. At the end of 3 months, seven cases showed signs of radiographic failure in FC group. Three cases in NaOC1 group showed pathosis as PDL widening, interradicular and periradicular radiolucency by the end of 3 months and the same cases continued to show failure after 6 months observation also.

Thereby the success rate for FC, NaOCl group was 76.9% at 3 months period and 72% at the end of 6 months, respectively, as depicted in Table 6 which represents the comparison of P value for radiographic success rates among the two groups, indicating statistically significant P = 0.055 between FC and NaOCl group.

DISCUSSION

Children aged 5 to 8 years were selected as per the inclusion and exclusion criteria for the study, irrespective of their sex. The age group was selected taking into consideration the lack of cooperation of children <5 years of age and physiologic root

Table 5: Evaluation of radiological parameters between formocresol and sodium hypochlorite

| Radiological | Formocresol | | Sodium hypochlorite | |
|--------------------------------|-------------|----------|---------------------|----------|
| parameters | 3 months | 6 months | 3 months | 6 months |
| Interradicular radiolucency | | | | |
| Present | 2 | 3 | 1 | 1 |
| Absent | 24 | 22 | 26 | 25 |
| Periodontal ligament widening | | | | |
| Present | 1 | 2 | 1 | 1 |
| Absent | 25 | 23 | 26 | 25 |
| Periapical radiolucency | | | | |
| Present | 0 | 2 | 1 | 1 |
| Absent | 26 | 23 | 26 | 25 |
| Interradicular resorption | | | | |
| Present | 0 | 0 | 0 | 0 |
| Absent | 25 | 25 | 27 | 26 |

Table 6: Radiological success rate of two groups at3 months and 6 months

| Radiological success | Formocresol (%) | Sodium hypochlorite (%) | Р |
|-----------------------------|-----------------|----------------------------|-------|
| Success rate at 3 months | 76.9 | 88.9 | 0.051 |
| Success rate at 6 months | 72 | 88.4 | 0.055 |

Pearson's Chi-square test; P>0.005 statistically not significant

resorption (greater than three-fourth of root). Above 8 years of age. The first and second molars of both arches were included in the present study.

Studies on FC therapy have put the clinical success rate between 70% and 90%.^[20] However, variable histological results were also reported in contrast to the clinical success rate. Instead of preserving vital pulpal tissue, chronic inflammation and necrotic tissue were found.^[20,21] Another problem with FC is its systemic distribution from the pulpotomy site. Pruhs *et al.*^[22] found a relationship between primary teeth treated with FC and enamel defects in the permanent successors. The allergenic and mutagenic properties of formaldehyde have been demonstrated in animal models, but not in humans. Cysts have also been found to be associated with the pulpotomized teeth.^[20]

Furthermore, the WHO has estimated that the use of FC through air, water, and food is 1.5–14 mg/day (mean 7.8 mg/day). For one pulpotomy procedure, the estimated dose of formaldehyde associated, assuming a 1:5 dilution of FC placed on cotton pellet has been squeeze dried, is 0.02–0.1 mg. Thus, there is no consequential risk of carcinogenesis associated with the use of formaldehyde in pediatric pulp therapy. The potential systemic effects of FC have been shown to be minimal based

on a recent study that examined FC levels in the bloodstream of children having pulpotomies under general anesthesia.

Formaldehyde was undetectable above baseline plasma concentration, and cresol was undetectable in all samples.^[23] Yet, Milnes^[24] revealed the use of FC with 190,000 ppm formaldehyde safe for pulpotomy in the treatment in children.

In the present study, FC showed clinical success rates of 92.3% and 86% after 3 and 6 months, which is in accordance with the findings of Erdem *et al.*^[25] The major clinical failure was due to formation of abscess (8%) and premature exfoliation (8%), which is in accordance with the study by Berger.^[26] They reemphasized the fact that the fixation of pulp tissue using FC is never complete.

In the present study, after 6 months, in the FC group, two teeth showed periapical radiolucency and two other teeth showed intraradicular radiolucency. These findings of failure have also been reported in various previous studies.^[27,28] The pathological radiolucency in the FC group may have been due to the smaller molecular size of FC, which may cause seepage into the apical region through the pulpal canals or into the furcation area through accessory canals or the pulpal floor, as it is thin, porous, and permeable in nature, in primary molars.^[29,30] In addition, FC even in reduced concentration has the potential to result in negative immunologic, systemic, toxicological, and overt clinical consequences.

In a study done by Vargas *et al.* (2006), FC pulpotomies lead to premature exfoliation up to 13%, whereas in the present study, 8% cases were recorded.^[31] The clinical success rate of FC pulpotomy in the present study was attributed to its germicidal action. The chemical bonding with the proteins of microorganisms is the basis for bactericidal action and fixative qualities of FC.^[32]

Regarding the radiographic success rates of the present study, it was found to be 76.9% after 3 months and 72% after 6 months, which were similar to the results obtained by Vargas *et al.* (2006) and Zealand *et al.* (2010).^[31,33] The major radiographic failures of the study were due to interradicular radiolucency (12%), followed by periapical radiolucency (8%) and PDL widening (8%). The probable reason is due to fixative effect of FC, ability of vapors to escape through apical foramen.^[34]

According to the results of the present study, the clinical, radiographic success rate of pulpotomy by NaOCl 5% was 88.9% and 88.4%, respectively, 3 and 6 months follow-up, which are in line with the findings of Vargas *et al.*^[31] In the present study, in 3 months follow-up, one case of PDL widening and interradicular and periradicular radiolucency was observed. However, in the 6 months follow-up, 1 case of PDL widening, interradicular radiolucency and periradicular radiolucency seen in 2 cases.

The findings of the present study indicated the clinical success rate of 96% for the medicament in the 3- and 6-month

follow-up and radiographic success rate of 88.9% and 88.4% in the 3- and 6-month follow-up, which are in agreement with the results of Asgary and Ehsani^[35] and Tabarsi *et al.*^[36]

The results of a study similar to the retrospective study of NaOCl pulpotomies in primary molars was evaluated by a total of 131 primary molars from 77 children were available for follow-up examinations (3–21 months). NaOCl pulpotomy had 95% clinical and 82% radiographic success rate; root resorption was the most common pathological finding.

The present randomized clinical trial study was conducted to analyze the success rate of primary molar pulpotomy using FC and NaOCl in the 3 and 6 months follow-up.

The highest rate of therapeutics failure in the present study was reported for furcation involvement, as widening of PDL space, which is different than the studies, internal resorption has been reported as the main cause of treatment failure.^[35,37]

Financial support and sponsorship Nil.

Conflicts of interest

There are no conflicts of interest.

REFERENCES

- Guideline on Pulp Therapy for Primary and Immature Permanent Teeth. Vol. 33. AAPD Reference Manual; 2012. p. 213-8.
- Ibricevic H, al-Jame Q. Ferric sulfate as pulpotomy agent in primary teeth: Twenty month clinical follow-up. J Clin Pediatr Dent 2000;24:269-72.
- Sherief BE, Dokky NA, Aly ZH. Comparative evaluation of Jojoba oil versus formocresol pulpotomy in primary molars – *In vitro* study (Histopathological and Immunohistochemical). Pak Oral Dent J 2009;29:85-92.
- Agamy HA, Bakry NS, Mounir MM, Avery DR. Comparison of mineral trioxide aggregate and formocresol as pulp-capping agents in pulpotomized primary teeth. Pediatr Dent 2004;26:302-9.
- García-Godoy F, Novakovic DP, Carvajal IN. Pulpal response to different application times of formocresol. J Pedod 1982;6:176-93.
- Myers DR, Pashley DH, Whitford GM, McKinney RV. Tissue changes induced by the absorption of formocresol from pulpotomy sites in dogs. Pediatr Dent 1983;5:6-8.
- Hill SD, Berry CW, Seale NS, Kaga M. Comparison of antimicrobial and cytotoxic effects of glutaraldehyde and formocresol. Oral Surg Oral Med Oral Pathol 1991;71:89-95.
- Wu MK, Wang ME, Chang SP. Antibody formation to dog pulp tissue altered by a paste containing paraformaldehyde. Int Endod J 1989;22:133-7.
- Lewis BB, Chestner SB. Formaldehyde in dentistry: A review of mutagenic and carcinogenic potential. JAm DentAssoc 1981;103:429-34.
- Prasanna Kumar CB. Pulpotomy in primary teeth: A review. J Indian Adv Dent Spec 2011;2:29-31.
- Bashetty K, Hegde J. Comparison of 2% chlorhexidine and 5.25% sodium hypochlorite irrigating solutions on postoperative pain: A randomized clinical trial. Indian J Dent Res 2010;21:523-7.
- Poggio C, Arciola CR, Dagna A, Chiesa M, Sforza D, Visai L. Antimicrobial activity of sodium hypochlorite-based irrigating solutions. Int J Artif Organs 2010;33:654-9.
- Patel R, Cohenca N. Maturogenesis of a cariously exposed immature permanent tooth using MTA for direct pulp capping: A case report. Dent Traumatol 2006;22:328-33.
- Schulz KF, Altman DG, Moher D; CONSORT Group. CONSORT 2010 statement: Updated guidelines for reporting parallel group randomised trials. BMJ 2010;340:c332.

- Dean JA, Avery DR, Mcdonald RE. Treatment of deep caries, vital pulp exposure, and pulpless teeth. In: Dentistry for the Child and Adolescent. 9th ed. Missouri, United Kingdom: Mosby Elsevier; 2011. p. 343-65.
- Conti TR, Sakai VT, Fornetti AP, Moretti AB, Oliveira TM, Lourenço Neto N, *et al.* Pulpotomies with Portland cement in human primary molars. J Appl Oral Sci 2009;17:66-9.
- Holan G, Eidelman E, Fuks AB. Long-term evaluation of pulpotomy in primary molars using mineral trioxide aggregate or formocresol. Pediatr Dent 2005;27:129-36.
- Ekstrand KR, Ricketts DN, Kidd EA. Reproducibility and accuracy of three methods for assessment of demineralization depth of the occlusal surface: An *in vitro* examination. Caries Res 1997;31:224-31.
- Huth KC, Paschos E, Hajek-Al-Khatar N, Hollweck R, Crispin A, Hickel R, et al. Effectiveness of 4 pulpotomy techniques – Randomized controlled trial. J Dent Res 2005;84:1144-8.
- Fei AL, Udin RD, Johnson R. A clinical study of ferric sulfate as a pulpotomy agent in primary teeth. Pediatr Dent 1991;13:327-32.
- Røolling I, Lambjerg-Hansen H. Pulp condition of successfully formocresol-treated primary molars. Scand J Dent Res 1978;86:267-72.
- Pruhs RJ, Olen GA, Sharma PS. Relationship between formocresol pulpotomies on primary teeth and enamel defects on their permanent successors. J Am Dent Assoc 1977;94:698-700.
- Walker LA, Sanders BJ, Jones JE, Williamson CA, Dean JA, Legan JJ, et al. Current trends in pulp therapy: A survey analyzing pulpotomy techniques taught in pediatric dental residency programs. J Dent Child (Chic) 2013;80:31-5.
- Milnes AR. Is formocresol obsolete? A fresh look at the evidence concerning safety issues. J Endod 2008;34 7 Suppl: S40-6.
- Erdem AP, Guven Y, Balli B, Ilhan B, Sepet E, Ulukapi I, *et al.* Success rates of mineral trioxide aggregate, ferric sulfate, and formocresol pulpotomies: A 24-month study. Pediatr Dent 2011;33:165-70.
- 26. Berger JE. A review of the erroneously labeled "mummification"

techniques of pulp therapy. Oral Surg Oral Med Oral Pathol 1972;34:131-44.

- Al-Dahan ZA. Clinical and radiographically evaluation of pulpotomy in primary molars treated with pulpotec (PD), formocresol and MTA. Pedod Orthod Prev Dent 2013;25:164-70.
- Farrokh Gisoure E. Comparison of three pulpotomy agents in primary molars: A randomised clinical trial. Iran Endod J 2011;6:11-4.
- Zhang L, Steinmaus C, Eastmond DA, Xin XK, Smith MT. Formaldehyde exposure and leukemia: A new meta-analysis and potential mechanisms. Mutat Res 2009;681:150-68.
- Ringelstein D, Seow WK. The prevalence of furcation foramina in primary molars. Pediatr Dent 1989;11:198-202.
- Vargas KG, Packham B, Lowman D. Preliminary evaluation of sodium hypochlorite for pulpotomies in primary molars. Pediatr Dent 2006;28:511-7.
- Shivayogi MH, Shoba DD. Comparision investigation of clinical and radiographical signs of MTA and formocresol on pulpotomized human primary molars. CCD 2010;1:146-51.
- Zealand CM, Briskie DM, Botero TM, Boynton JR, Hu JC. Comparing gray mineral trioxide aggregate and diluted formocresol in pulpotomized human primary molars. Pediatr Dent 2010;32:393-9.
- Kurji ZA, Sigal MJ, Andrews P, Titley K. A retrospective study of a modified 1-minute formocresol pulpotomy technique part 1: Clinical and radiographic findings. Pediatr Dent 2011;33:131-8.
- Asgary S, Ehsani S. Permanent molar pulpotomy with a new endodontic cement: A case series. J Conserv Dent 2009;12:31-6.
- Tabarsi B, Parirokh M, Eghbal MJ, Haghdoost AA, Torabzadeh H, Asgary S. A comparative study of dental pulp response to several pulpotomy agents. Int Endod J 2010;43:565-71.
- Ruby JD, Cox CF, Mitchell SC, Makhija S, Chompu-Inwai P, Jackson J. A randomized study of sodium hypochlorite versus formocresol pulpotomy in primary molar teeth. Int J Paediatr Dent 2013;23:145-52.

65